





□□□□ 1MCP/IP □□□2MCP□PIP □□□3MCP □□□□□□□□

□ 2□□□□□□ XP

Image



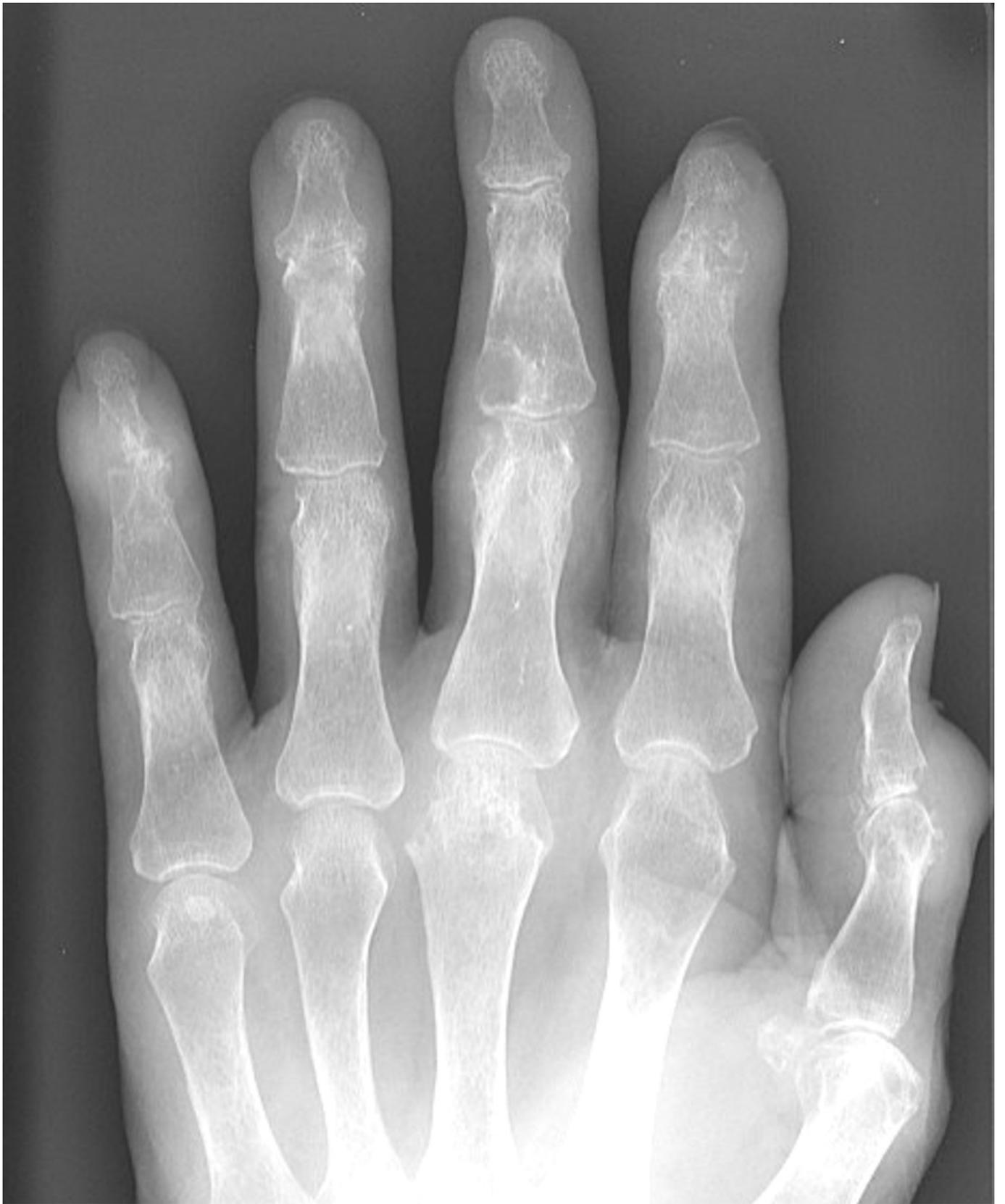

Figure 3: Radiograph of the hand showing the "overhanging edge" of the distal radius.

CTX00042JG0002  
2024年10月

XXXXXXXXXX XXXXXXXX  
XXXXXXXX

XXXXXXXXXXXXXXXXXXXX

XXXXXX

---

**Source URL:** [https://prod.pro.novartis.com/jp-ja/support/lecture/joint\\_finding/case010](https://prod.pro.novartis.com/jp-ja/support/lecture/joint_finding/case010)